### Vascular lab report

Assessed by: Suleman Choudhury

Anterior view

Posterior view



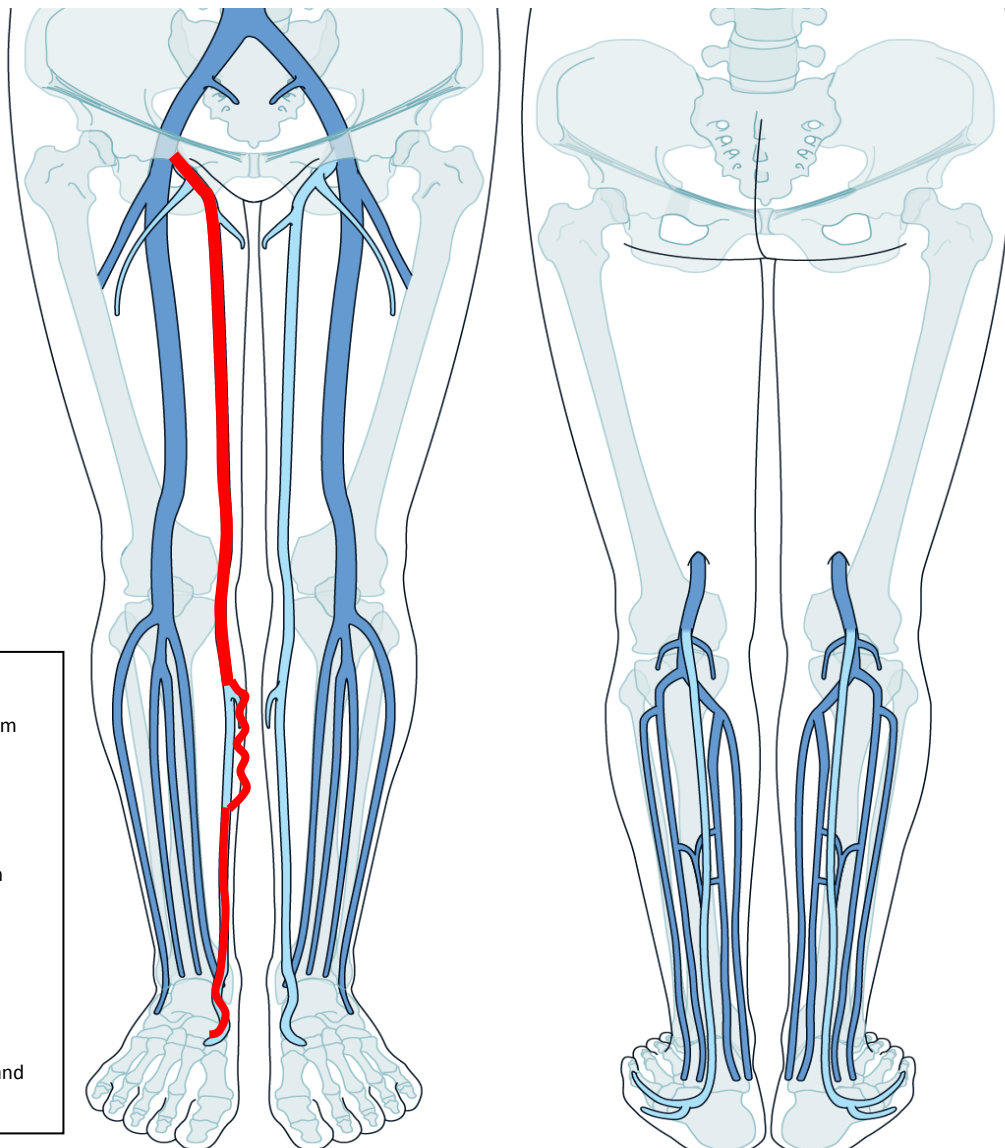

#### Right GSV

Proximal thigh – 6.3mm

Mid-thigh – 8.5mm

Distal thigh – 5.4mm

Proximal calf – 4.9mm

Mid-calf – 3.2mm

Distal calf – 3.3mm

The GSV lies straight and within the fascia



red colour denotes reflux



Competent superficial vein



Competent deep vein



Deep vein scarring

---

**US Doppler lower limb veins Rt:**

The Sapheno-Femoral Junction (SFJ) and Greater Saphenous vein (GSV) are patent and incompetent. The GSV fills a varicose vein (5.2mm) in the proximal calf which rejoins the mid-calf GSV.

The Sapheno-Popliteal Junction (SPJ) and Short Saphenous vein (SSV) are patent and competent.

All deep veins are all patent and competent.

No incompetent perforators detected.

**US Doppler lower limb veins Lt:**

The Sapheno-Femoral Junction (SFJ) and Greater Saphenous vein (GSV) are patent and competent.

The Sapheno-Popliteal Junction (SPJ) and Short Saphenous vein (SSV) are patent and competent.

All deep veins are all patent and competent.

No incompetent perforators detected.

---

---